MALLAKKA PALLAVENI 08/05/2022 11:12:32

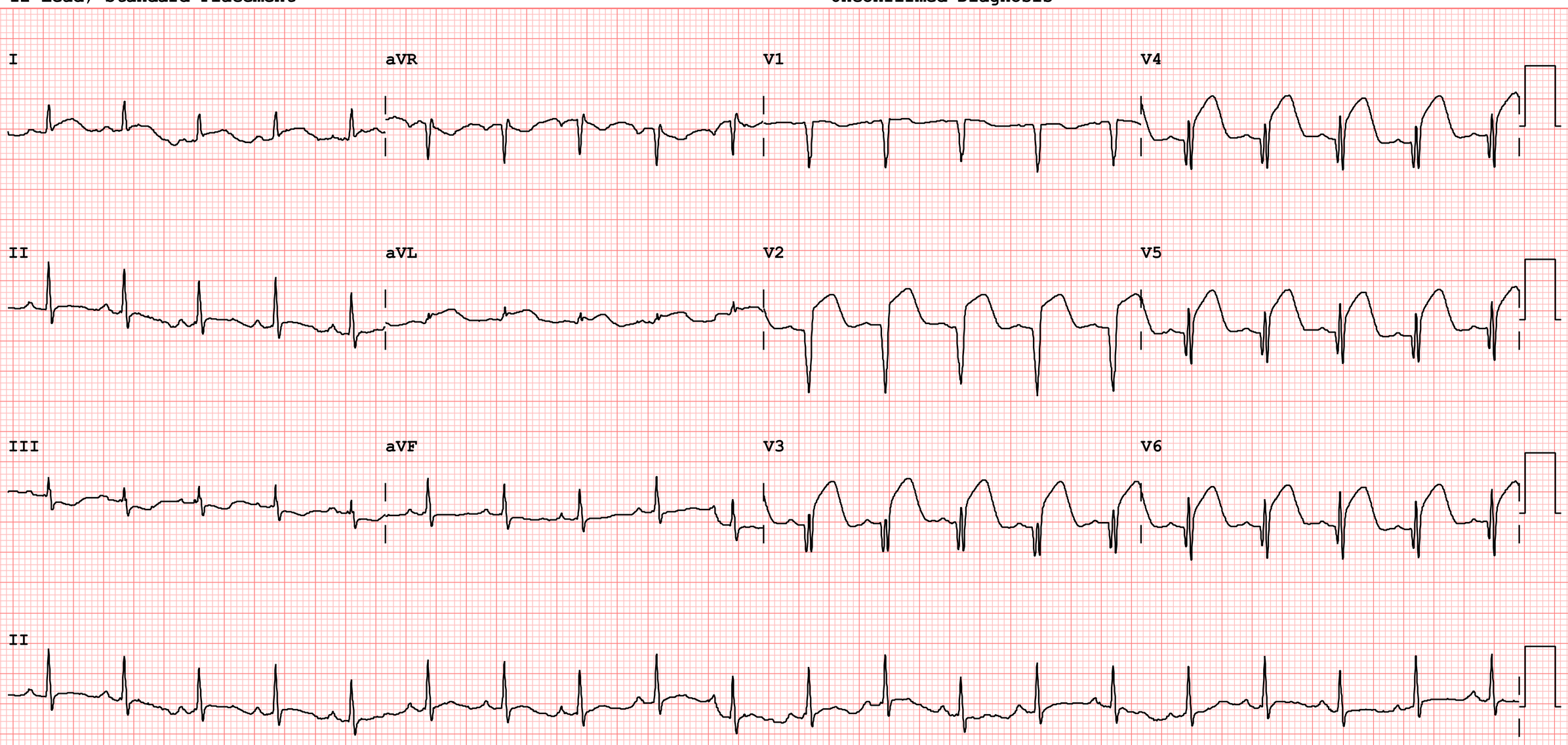
70 Years Female SRINIVASA HEART CENTRE,HNK,WGL.

Rate	119	. SINUS TACHYCARDIA	rate> 99
RR	504	. ANTEROLATERAL INFARCT, ACUTE (LAD)	ST >0.20mV, V2-V6,I,aVL
PR	124		
QRSD	71		
QT	313		
QTcB	441		
QTcF	393		
--AXIS--			
P	41		
QRS	31		
T	1		

- ABNORMAL ECG -

>>> Acute MI <<<

12 Lead; Standard Placement Unconfirmed Diagnosis



Device: Speed: 25 mm/sec Limb: 10 mm/mV Chest: 10.0 mm/mV F 60~ 0.15-150 Hz 100B CL P?